

FIG. 1(a)

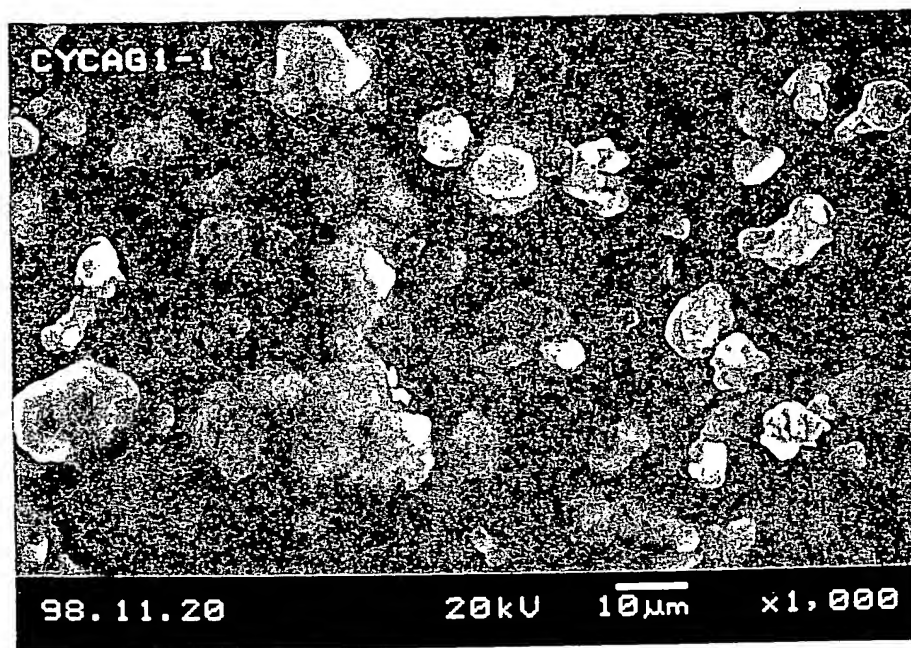

FIG. 1(b)

FIG. 2



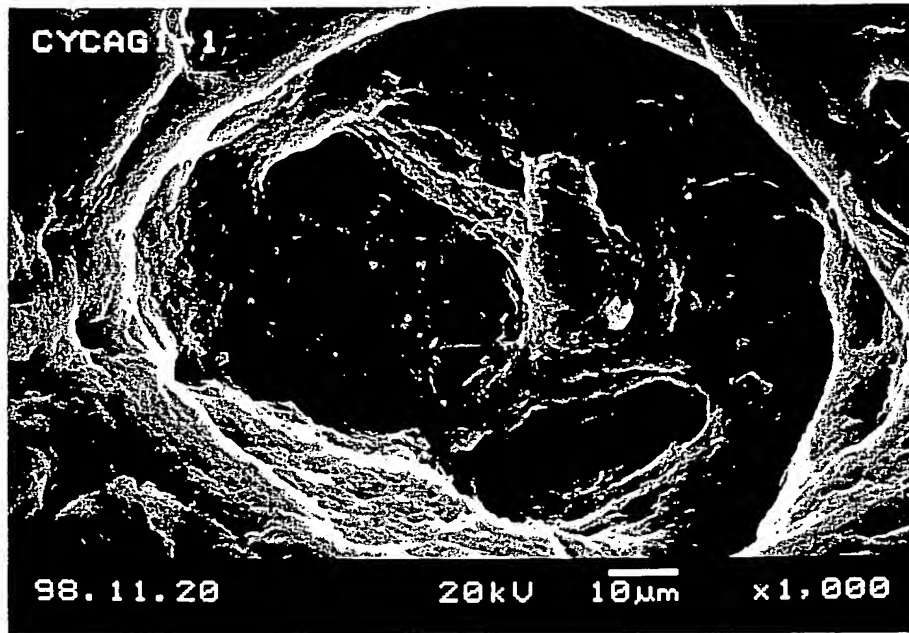

10009265.121001

FIG. 3 (a)

FIG. 3 (b)

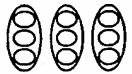
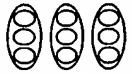











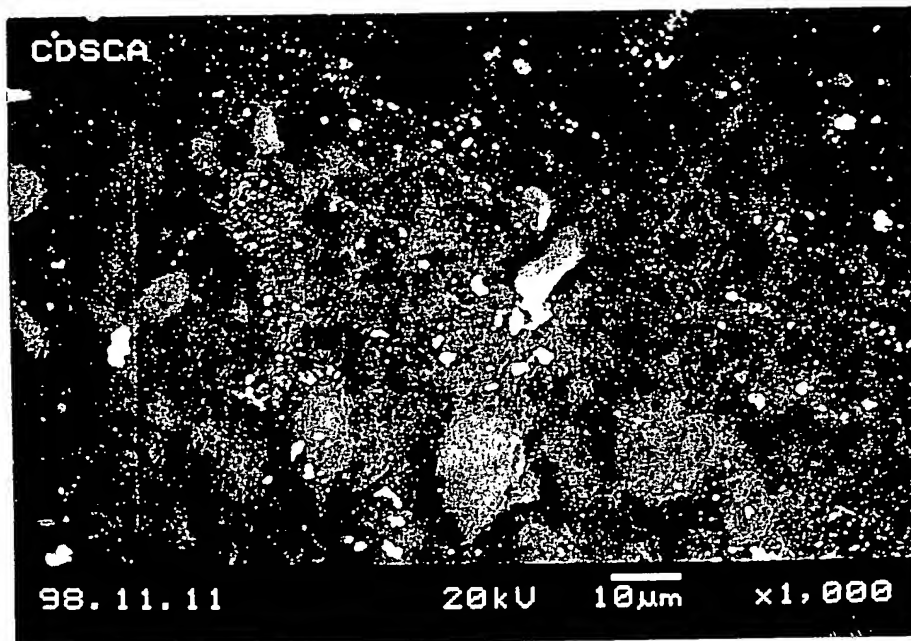

FIG. 4



10009265.121001

FIG. 5

	stomach	duodenum	jejunum	ileum	cecum	colon	excreta
4h							
6h							
8h							
10h							
12h							
14h							
24h							






-  Enteric capsule not disintegrated
-  Unchanged seamless soft capsule
-  Browned seamless soft capsule
-  Blackened seamless soft capsule (film strength decreased)
-  Burst seamless soft capsule (content liquid leaked)

FIG. 6 (a)

FIG. 6 (b)

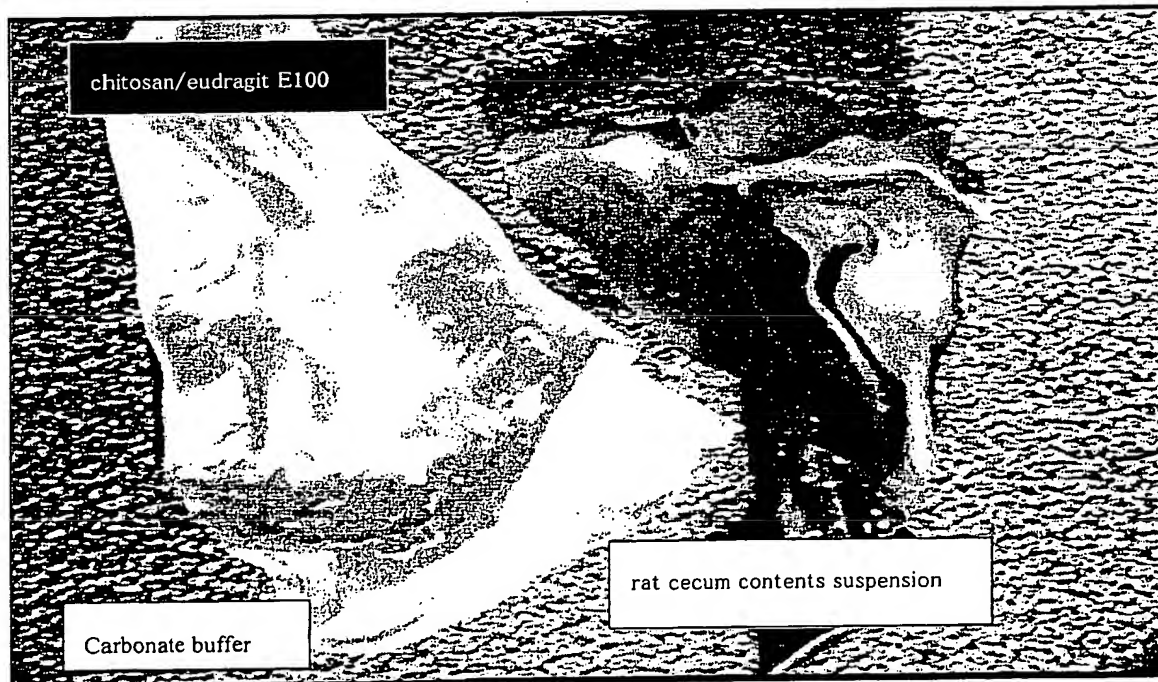

FIG. 7

